

BPH

CASE HISTORY

Case -1

NAME : Mr.S

REF.NO : D-4044

AGE : 62years

ADD : Chennai -88

Presenting Complaints :

Difficulty in passing urine since 1 year.



History of presenting complaints:

- ❑ Difficulty in passing urine with Irritation in urethra since 1 year.
- ❑ Urging of urine D/5-N/5.
- ❑ Sleep disturbed due to urination.
- ❑ Dribbling < after urination.
- ❑ Gas ,Indigestion since 3 years.
- ❑ Pain in left side of face after extraction of wisdom tooth.
- ❑ Mouth ulcer in tongue with offensive saliva.

Past History:

- IHD-3 years back
- Trigeminal neuralgia – 2 years back
- Hyperlipidemia
- Amoebiasis

Family History :

Father – Cardiac Patient
- Prostatomegaly

HOMOEOPATHIC HISTORY

Physical generals:

- ❖ App - Normal
- ❖ Thirst - Normal
- ❖ Stool - Normal
- ❖ Urine - Difficulty in passing urine. D/5-N/5
- ❖ Sweat - Profuse in palm & soles
- ❖ Likes - Sweets
- ❖ Thermal - Chilly patient ; Wants to cover

Mental Generals:

- Social Person
- Emotional
- Fear of disease especially about prostate gland.

INVESTIGATION:

USG : 19/2/08

Moderate Prostatomegaly

Measurement-45x40.4 x 38.5 mm

Volume – 36 ml

No PVU

Post cholecystectomy

PSA – Normal

I PRESCRIPTION: 6/04/08

Rx

1. Acid nit 200 3dose

TDS

2. Thuja 1m 1dose

Morning B/F

3. Fer Pic 3x

2-0-2 A/F

FOLLOW UP: 28/4/08

Breathing distress while walking.

Rx

Repeat as above

+

Digitalis 30 6dose TDS

31/5/08:

- Complaints better
- Constipation, ribbon like stool

Rx

Repeat as above (except Digitalis 30)

+

Arnica 200 6dose TDS

18/6/08:

- Stool better .
- Urging to urinate reduced.

Rx

Repeat as above (except arnica 200)

22/08/08:

No complaints

Rx

Repeat as above.

16/09/08:

Burning urination with difficulty and delay.

Rx

Repeat as above

+

Clematis 30 1d

4- Pills TDS

15/10/08:

Burning urination decreased.

Rx

Repeat as above (except clematis 30)

Re-scan: 22/11/08

Prostate size decreased.

Weight decreased-16gm.

**Normal Liver, Spleen, Pancreas, Kidneys,
Bladder, Prostate.**

Treatment based

- ❖ Pathological
- ❖ Miasmatic &
- ❖ Organotherapy

*****CURED*****

BEFORE TREATMENT

BHARAT ScANS
The Complete Imaging Centre

BEFORE D/ 16/02/08

Patient Name	Mr. M. SUDHAMAN	Age/Sex	62 Years / Male
Patient ID	07190208	Visit No	1
Referred by	Dr. M.MARUDHUPANDIAN M.D	Visit Date	19/02/2008

WHOLE ABDOMEN - REPORT:

LIVER:

Liver is normal in size with uniform echotexture.
No focal alteration in echotexture.
Intrahepatic radicles appear normal.
Common duct appears normal without dilatation.
Portal vein and hepatic vein appear normal.

GALL BLADDER:

Gall bladder is not visualised.
Consistent with history of surgical removal.

PANCREAS:

Pancreas is normal in size. It shows uniform echotexture.
No evidence of calcification.

SPLEEN:

Spleen is normal in size and shows uniform echotexture.

AORTA / RETROPERITONEUM:

Aorta normal in calibre. I.V.C appears normal.
No significant Retroperitoneal lymphadenopathy.
No free fluid seen in the peritoneal cavity.

RIGHT KIDNEY:

Rt Kidney measures 91.8 x 39.4mm.
Normal cortical echoes.
Cortico-medullary differentiation is maintained.
Pelvicalyceal system appears normal.

LEFT KIDNEY:

Left Kidney measures 102 x 47.8mm.
Normal cortical echoes.
Cortico-medullary differentiation is maintained.
Pelvicalyceal system appears normal.



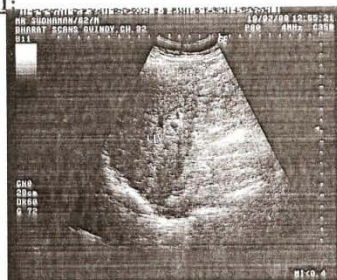

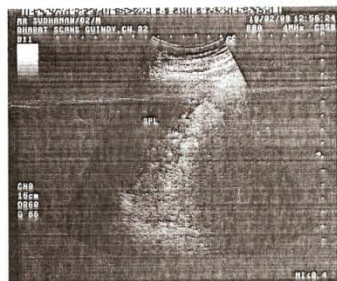

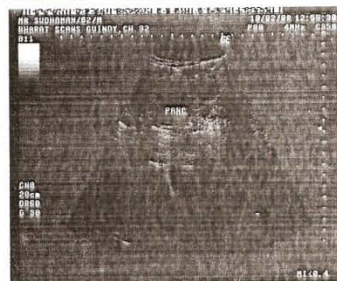

BHARAT ScANS
The Complete Imaging Centre

Patient Name	Mr. M. SUDHAMAN	Age/Sex	62 Years / Male
Patient ID	07190208	Visit No	1
Referred by	Dr. M.MARUDHUPANDIAN M.D	Visit Date	19/02/2008

BLADDER:

Bladder is normal in contour.
No abnormal intraluminal echoes.
Wall thickness appears normal.
No significant post void urine seen in bladder.

PROSTATE:

Prostate appears moderately enlarged.
It measures 45.0 x 40.4 x 38.5mm.
Volume of prostate is 36.6 ml.
It shows normal echo pattern.

IMPRESSION:

* POST CHOLECYSTECTOMY STATUS.

* MODERATE PROSTATOMEGALY

* NORMAL SONOGRAPHIC STUDY OF LIVER,
PANCREAS, KIDNEYS, BLADDER.

(Kindly correlate clinically)

Dr. S. Leve Joseph Devarajan, DMRD, DNB.,
Consultant Radiologist.



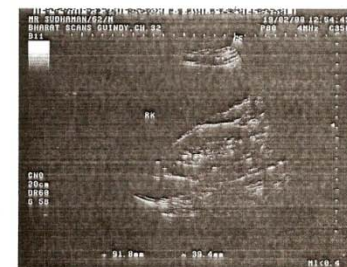

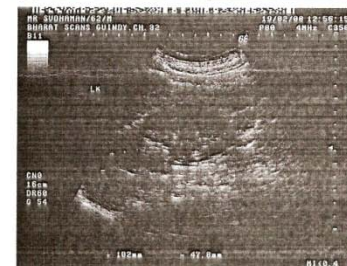

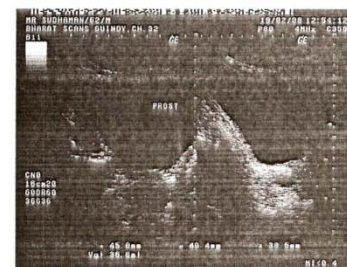

AFTER TREATMENT

AFTER D-4044/08

BALAJI SCAN CENTRE

6, GST. ROAD, KAMATCHI COLONY, SANATORIUM CHENNAI - 47

NAME: *Sudharam* AGE/SEX: 62/Male DATE: 23/11/08

REF BY: DR. *Jayakumar* MODALITY: ABDOMEN SCAN

SONOGRAPHY OF WHOLE ABDOMEN

Real time B mode scan done with 3.5 Mhz probe & abdomen is scanned in various planes.

LIVER:

The liver is normal in size, shape and has smooth margins and shows normal homogeneous echotexture. Portal and hepatic veins are normal. No evidence of any focal lesion seen. Intrahepatic biliary radicles are not dilated.

GALL BLADDER:

- Not imaged - H/o Surgery
The gall bladder is seen as a well distended, anechoic structure. No evidence of gall stones seen. The CBD is normal in caliber. No evidence of calculus seen in the Common bile duct.

SPLEEN:

The spleen is normal in size, shape and shows homogeneous echotexture. No evidence of any focal lesion.

PANCREAS:

The pancreas is normal in size, shape and shows homogeneous parenchymal echoes. No evidence of any solid or cystic mass lesion.

RETROPERITONIUM:

There is no evidence of any enlarged para aortic or Retroperitoneal lymph nodes. No mass lesion. The greater vessels like aorta and IVC normal. There is no ascites.

IMPRESSION:

GB - Not imaged - H/o Surgery
NORMAL LIVER, SPLEEN, PANCREAS, ~~GALLBLADDER~~

(P.T.O)



THANK YOU